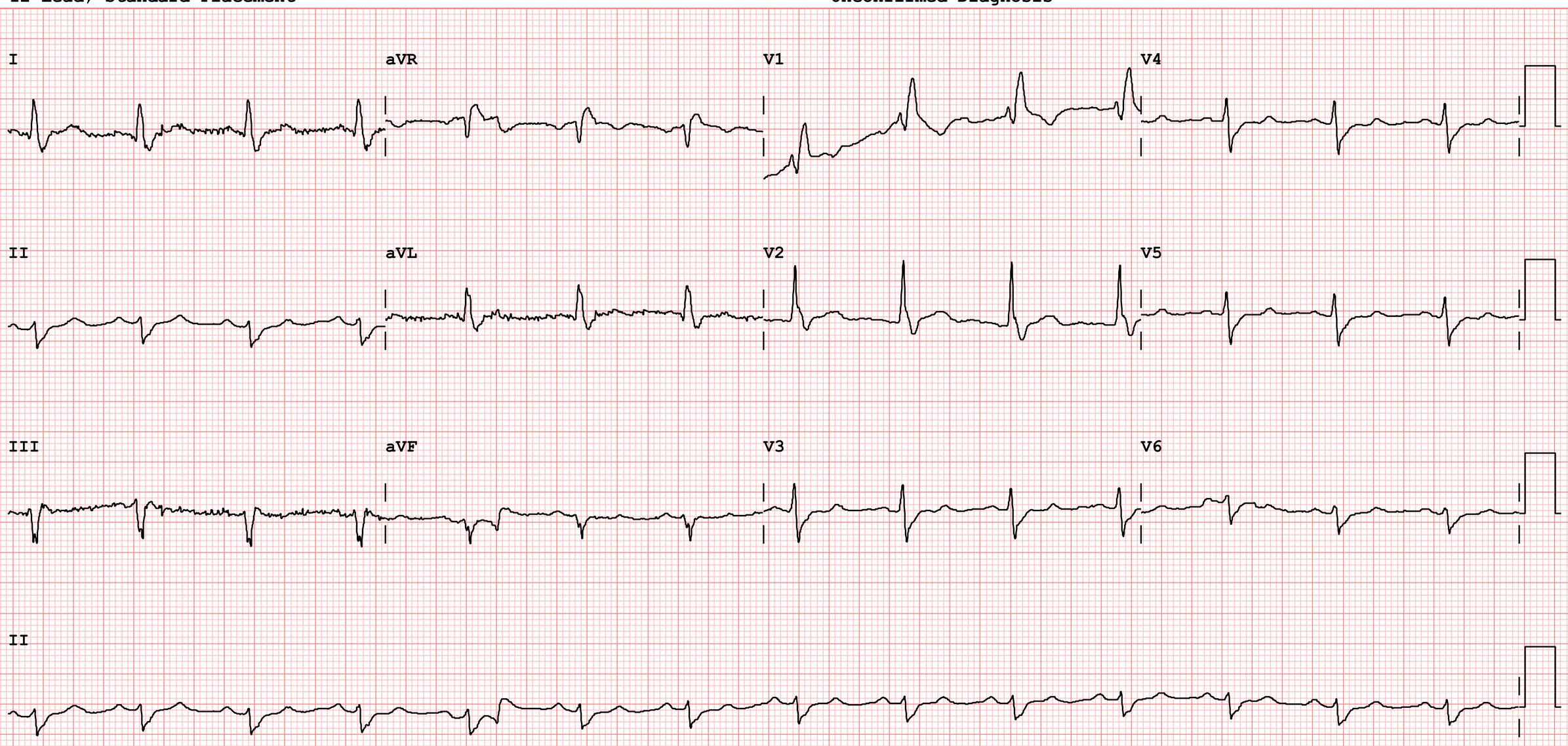
VENUGOPAL 18/07/2024 18:12:36

61 Years Male SRINIVASA HEART CENTRE,HNK,WGL.

Rate	83	. SINUS RHYTHM.....normal P axis, V-rate 50- 99
RR	723	. LEFT ATRIAL ENLARGEMENT.....P, P'>60mS, <-0.15mV V1
PR	145	. RBBB AND LAFB.....QRSd >120mS, axis(-40,240)
QRSD	176	. ABNORMAL LATERAL Q WAVES.....Q >35mS, V5 V6 I aVL
QT	408	. BASELINE WANDER IN LEAD(S) V1
QTcB	480	
QTcF	455	
--AXIS--		
P	55	
QRS	-85	
T	38	

- ABNORMAL ECG -

12 Lead; Standard Placement Unconfirmed Diagnosis



Device: Speed: 25 mm/sec Limb: 10 mm/mV Chest: 10.0 mm/mV F 60~ 0.15-150 Hz 100B CL P?